

## MIŠICE LOPATICE

elevacija



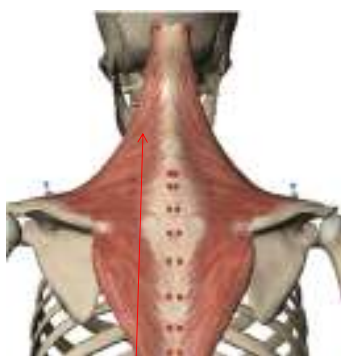

Trapezius – zgornji snopi



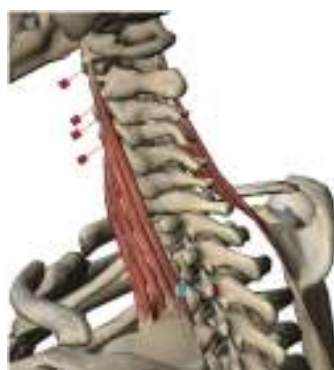

Levator scapulae

## addukcija

---



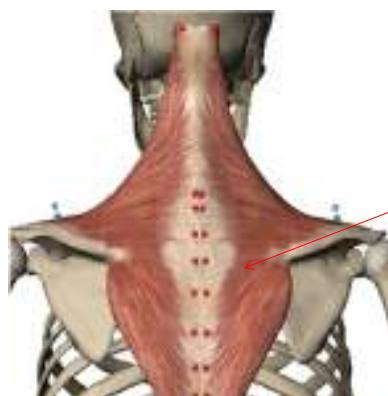

Trapezius – srednji snopi



## Addukcija in notranja rotacija

---



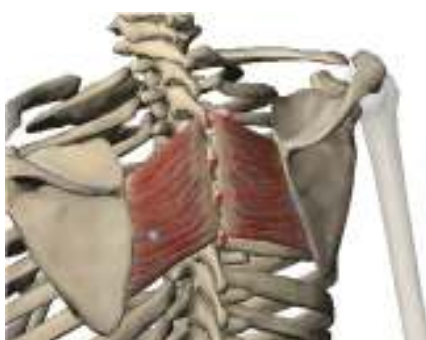

Rhomboideus major



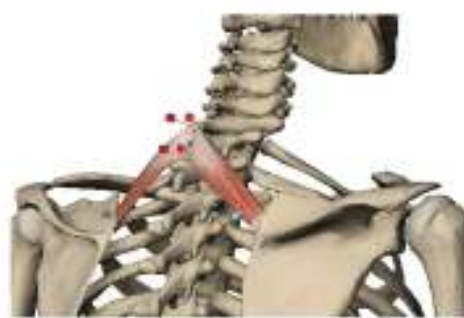

Rhomboideus minor



## Depresija in addukcija



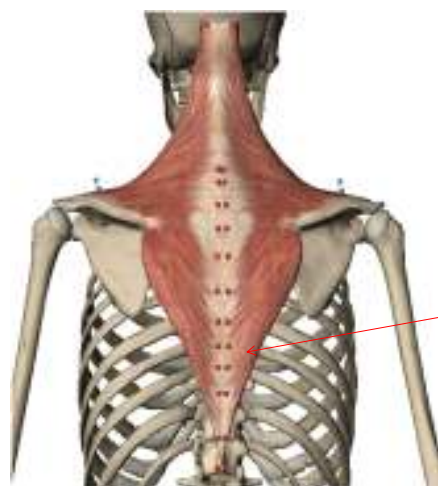

Trapezius – spodnji snopi



## Abdukcija in zunanja rotacija



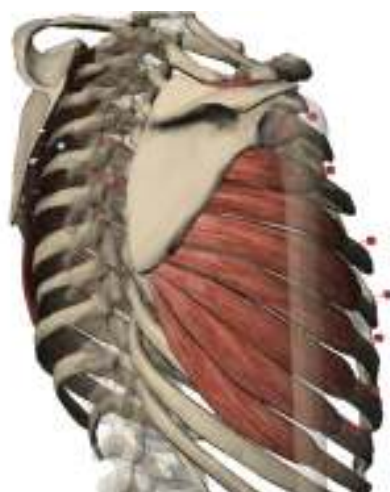

Serratus anterior

