Muscles of Hip and Thigh

Posterior View - Superficial Dissection



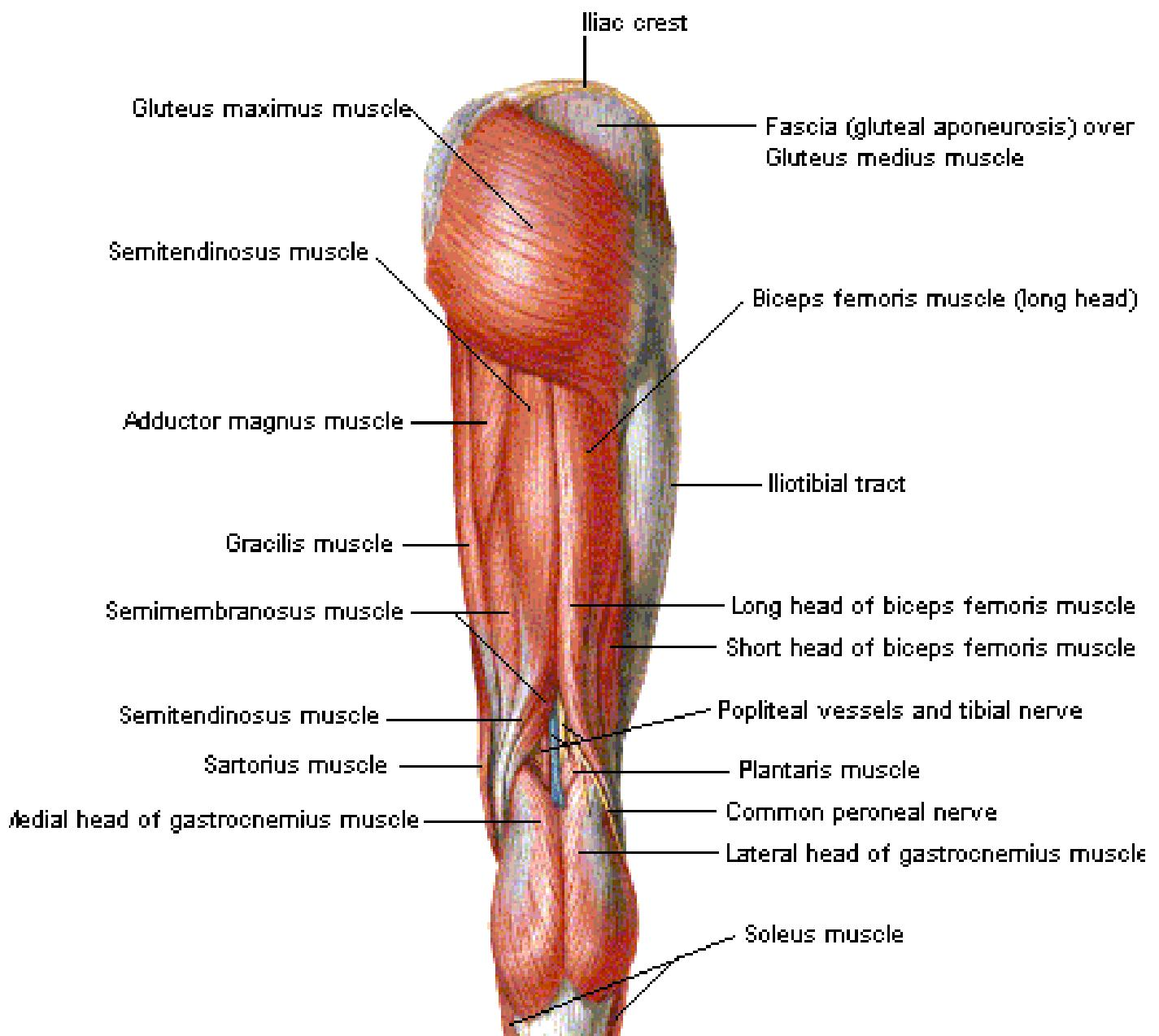

Muscles of Hip and Thigh

Posterior View - Deeper Dissection



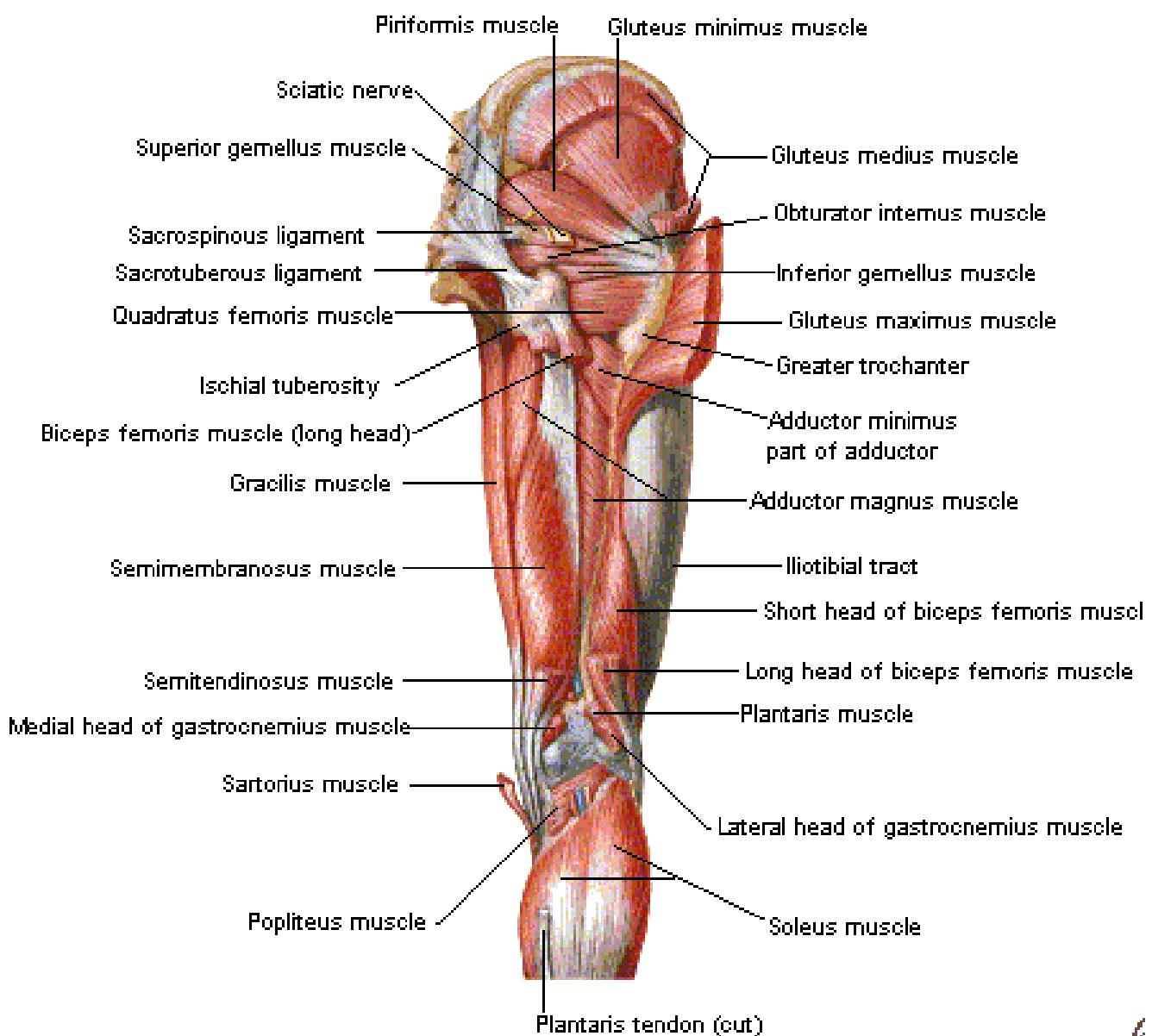

Muscles of Hip and Thigh

Lateral View



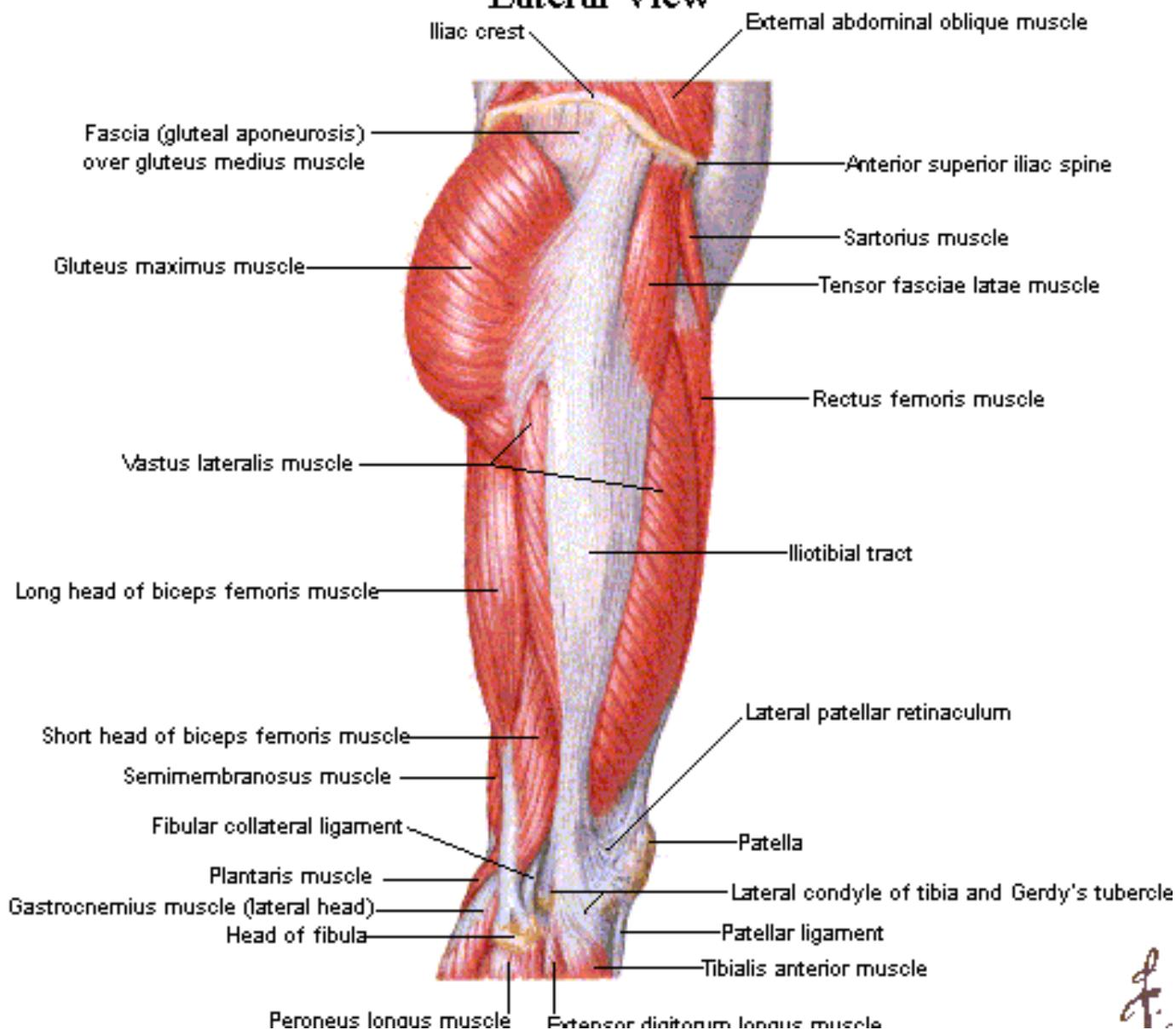

ATL

Muscles of Thigh

Anterior View - Superficial Dissection



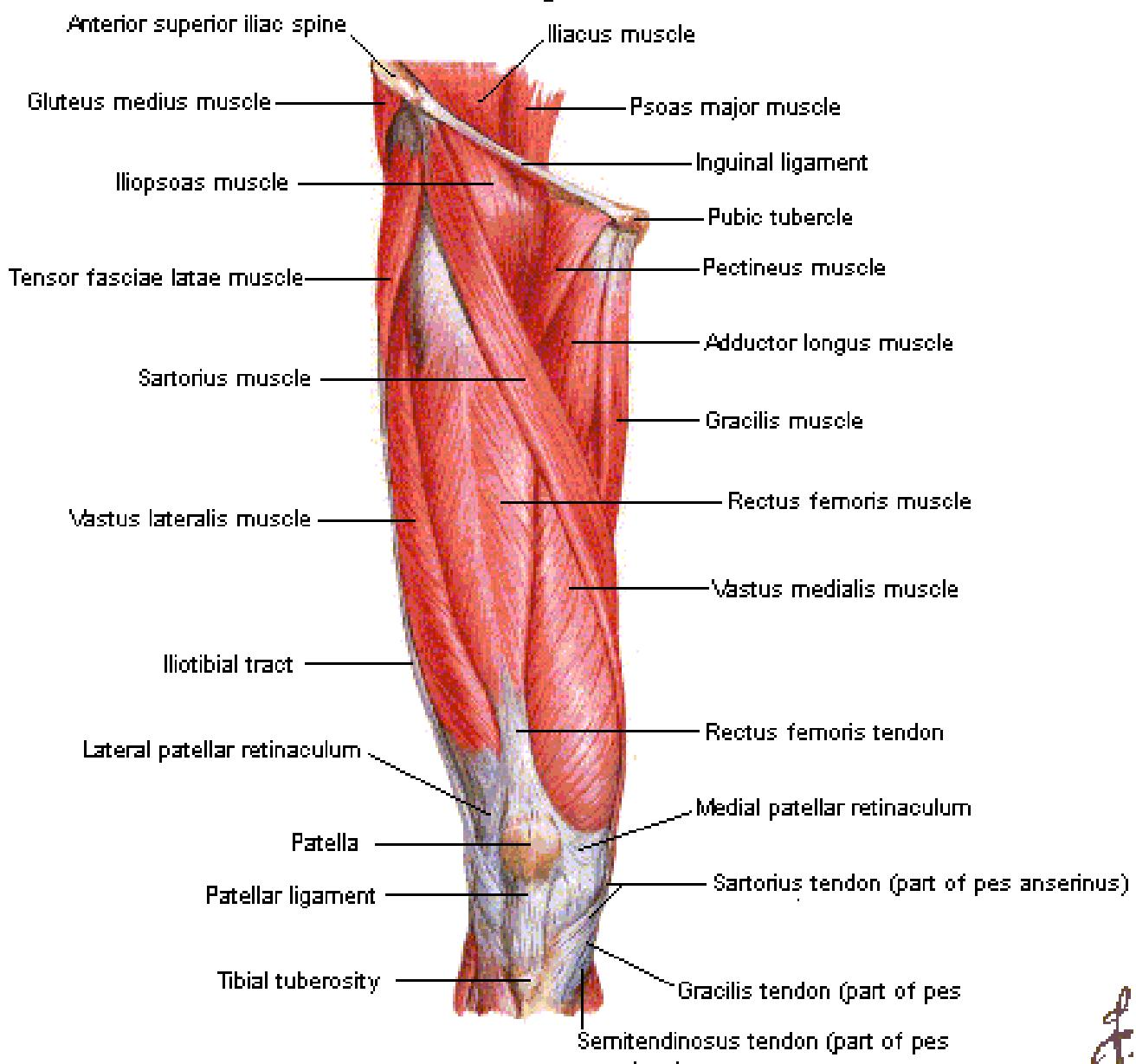

© 2013

Muscles of Thigh

Anterior View - Deeper Dissection



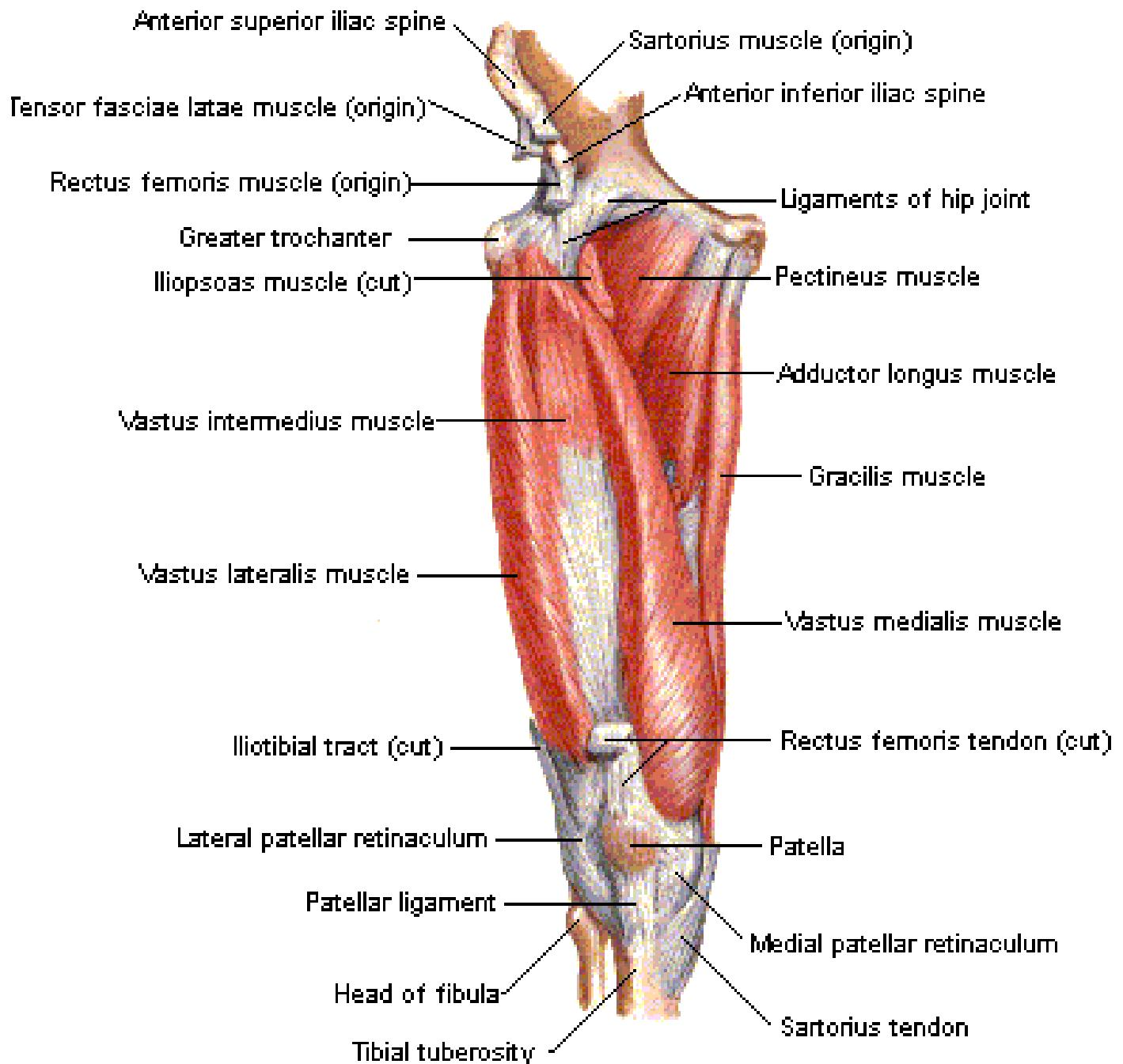

Muscles of Thigh

Anterior View - Deepest Dissection



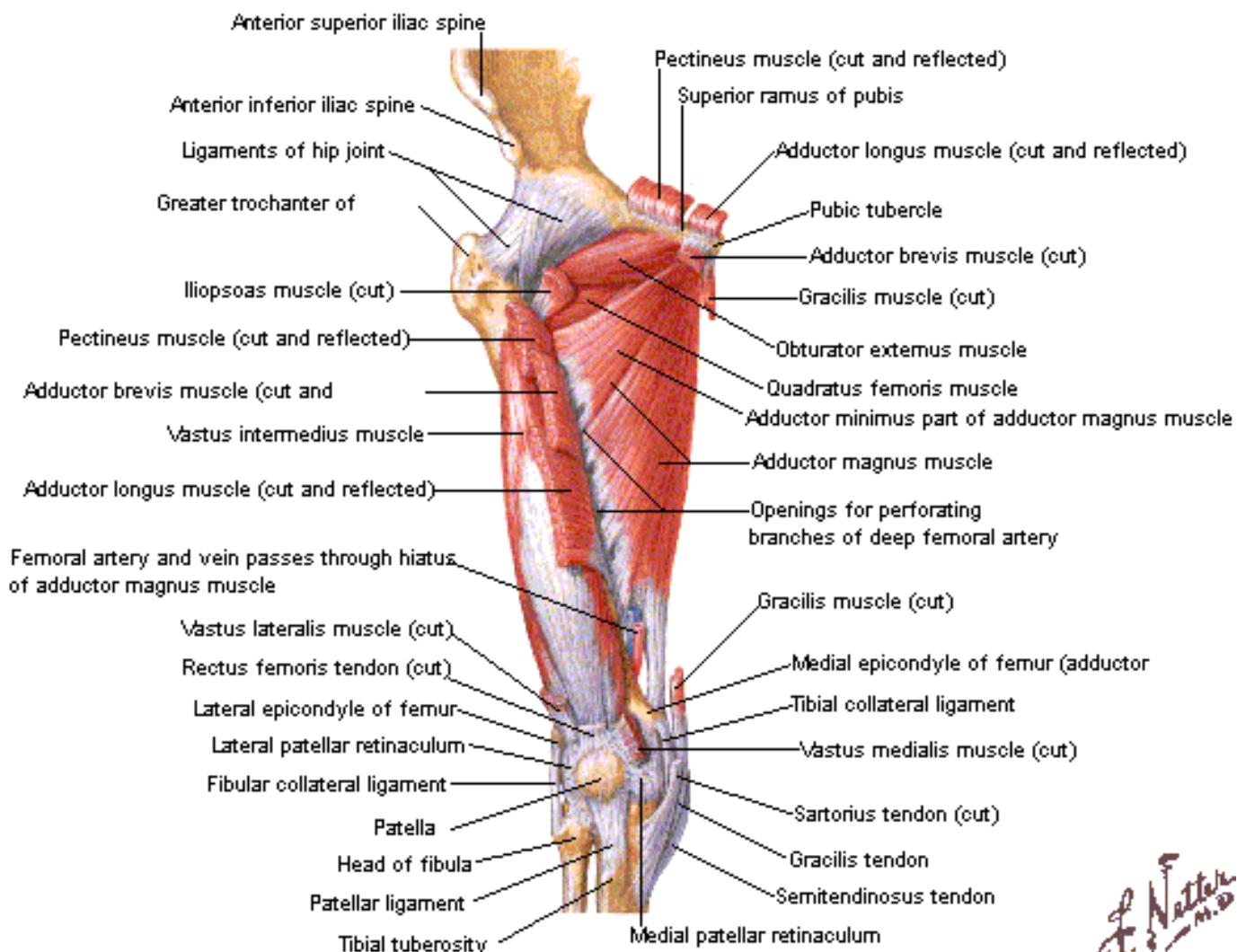

C. Nettekoven

Muscles of Leg [Superficial Dissection]

Posterior View



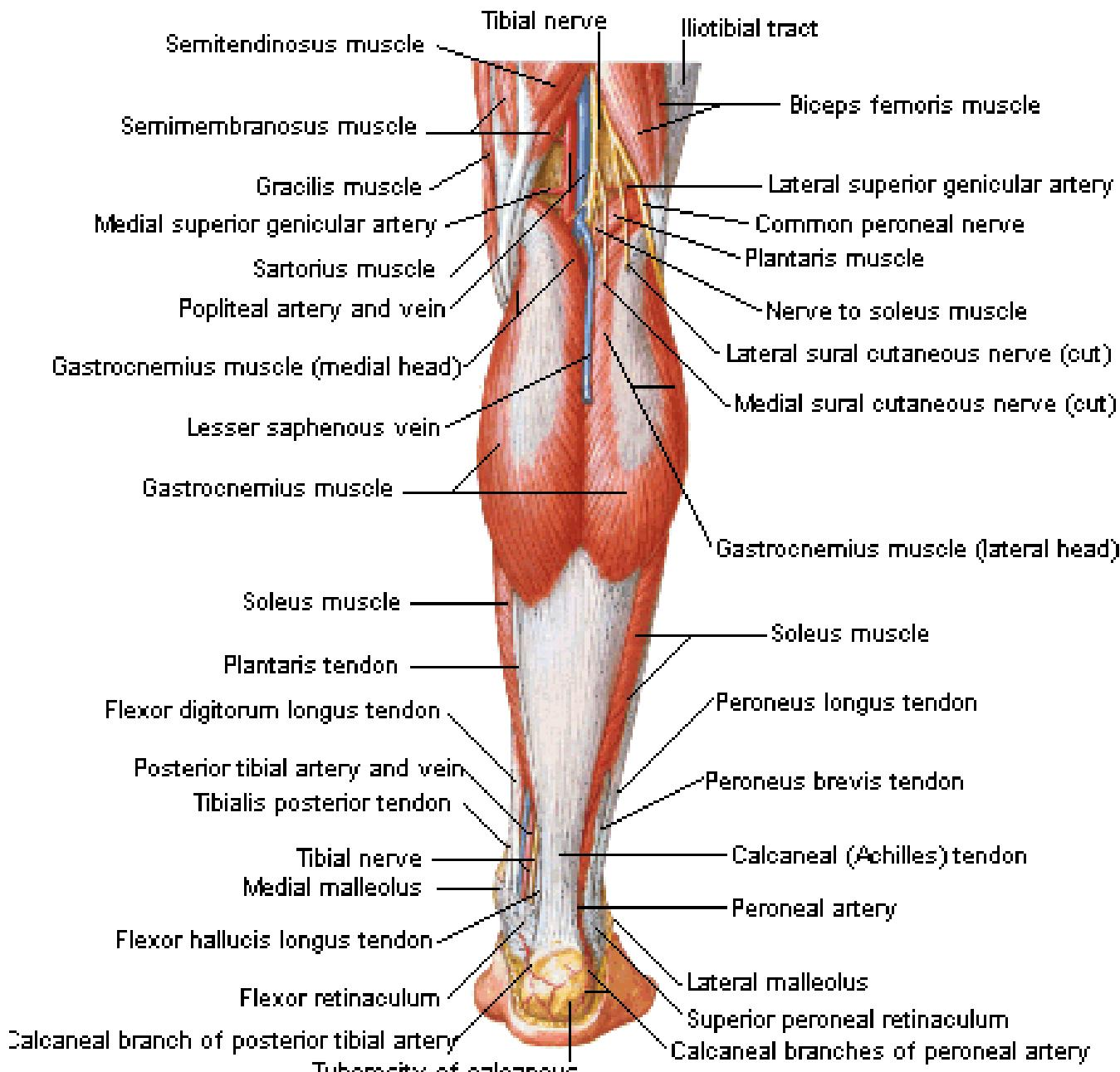

Muscles of Leg [Intermediate Dissection]

Posterior View



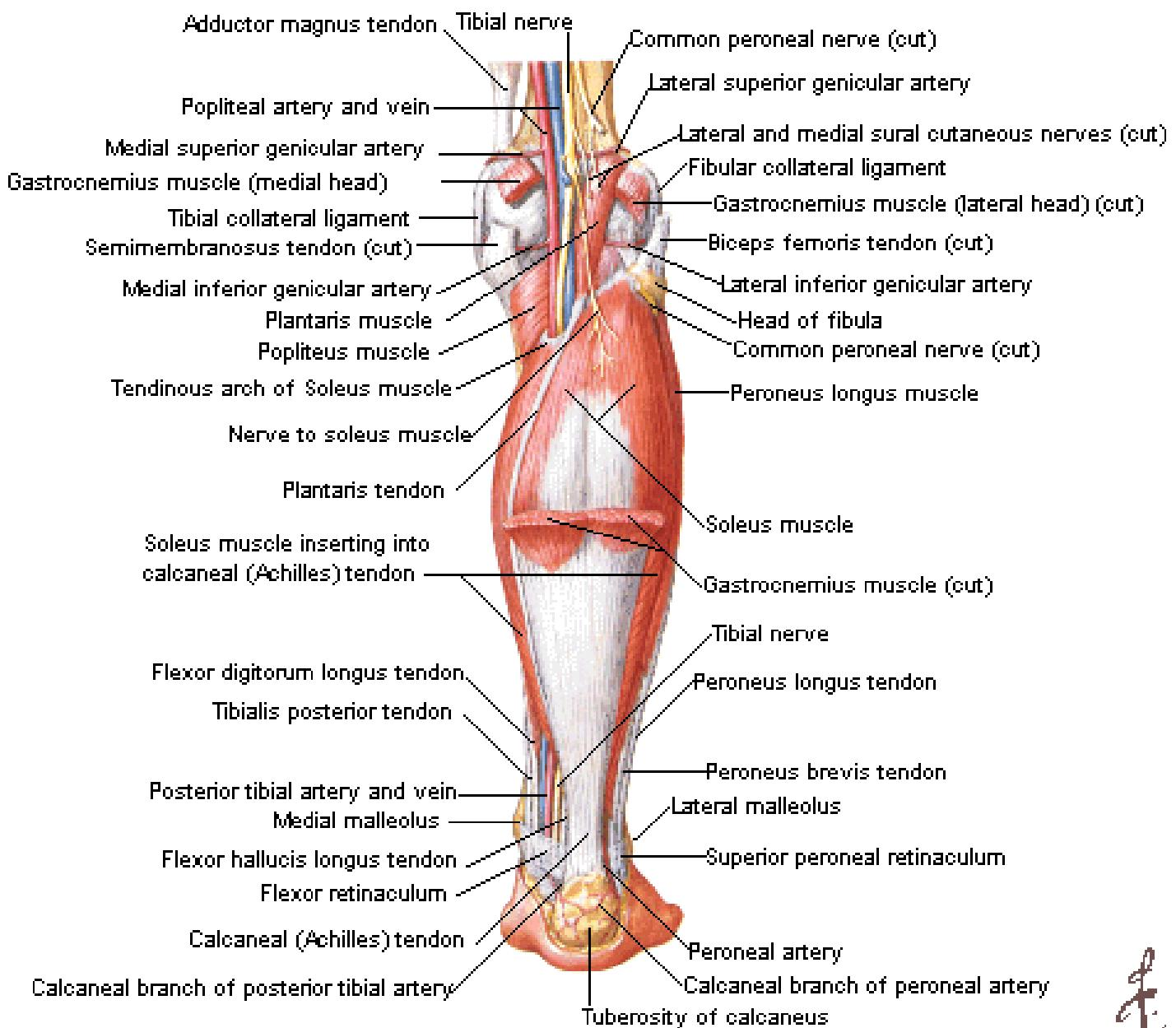

Muscles of Leg [Superficial Dissection]

Anterior View

